Maximizing Your nPOD Sample Request: Using Online Pathology and DataShare to Select the Right Cases for Your Study

MARIA BEERY, MS

NPOD SENIOR BIOLOGICAL SCIENTIST

IRINA KUSMARTSEVA, PHD

NPOD ORGAN PROCESSING AND PATHOLOGY CORE (OPPC) DIRECTOR

Objectives

- Review OPPC functions and case processing
- Find cases of interest
- Review donor clinical history
- View images using Online Pathology
- Order samples using DataShare

Resources

- Previous webinars
 - www.jdrfnpod.org/for-investigators
 - Online Pathology Information
 - Request Samples via DataShare
- Video tutorials DataShare Getting Started tab
 - https://npoddatashare.coh.org/labkey/project/home/begin.view?
- Sample request guidelines DataShare Specimen Inventory tab
- E-mail
 - npod@pathology.ufl.edu

Core Activities

- Receive and process organs for fresh, frozen, and fixed tissue samples.
 - We accept cases 24/7!
- Perform cell isolation and prepare serum and plasma.
- Screen tissue by immunohistochemistry.
- Scan whole slides to preserve digital images.
- •Quality Control screening of all tissues received including DNA, RNA and Cell Viability analysis.

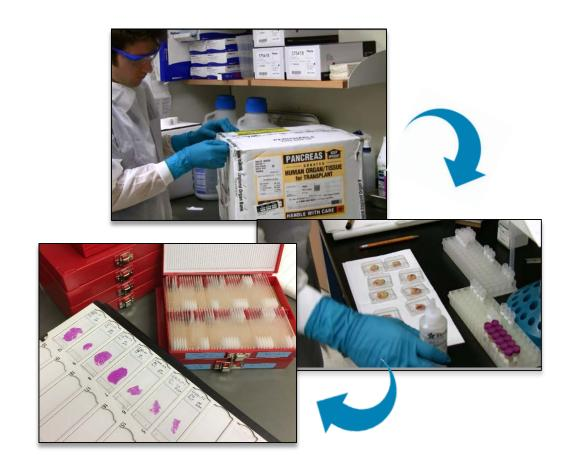

Investigator Support

- Distribute samples to investigators with nPOD approved projects
- Maintain DataShare and Online Pathology databases
 - Provide clinical information and laboratory results for each donor
 - Interpretive reviews of histopathology (Courtesy of Dr. Martha Campbell-Thompson)
 - Access to investigator data and publication links
 - On-line ordering system for samples

nPOD Sample Types

Pancreas

Spleen

Duodenum

PLN

nonPLN

Serum

Whole blood



OCT
Fresh Tissue
Blocks
frozen in OCT
media

Fresh

Tissue

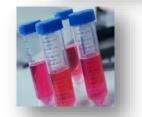

Cryopreserved Cells





Paraffin
Formalin-Fixed
ParaffinEmbedded
Tissue blocks



Snap Frozen
Vials with or
without
RNALater

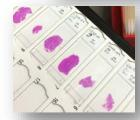

Paraffin or OCT Slides

Case Processing Basics

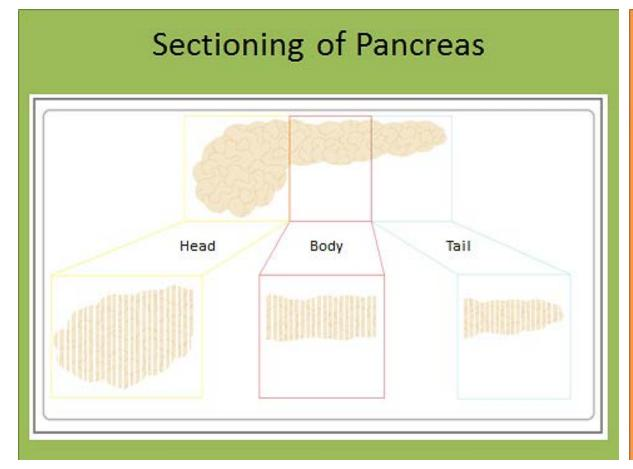

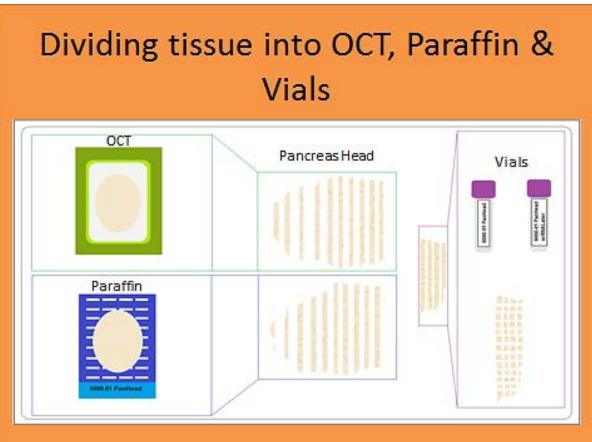

Previous Screening Panel

Stain	What does it show?	Example
H&E	General Morphology of the Tissue.	
Ki67+Insulin	Insulin: Are there still insulin-producing Beta cells in the islet? Ki67: Is there cell proliferation?	
CD3+Glucagon	Glucagon: Are there still glucagon- producing Alpha cells in the islet? CD3: Are there T-cells present and if yes, are they	
	attacking islets?	

Current Screening Panel

Stain	What does it show?	Example
H&E	General Morphology of the Tissue.	
Somatostatin+Insulin+ Pan Polypeptide+Glucagon	Hormone-producing Beta, Alpha, Delta, or PP cells in the islets.	
Ki67+Insulin+CD3+Glucagon	Hormone-producing Beta or Alpha cells in the islets. Ki67: Is there cell proliferation? CD3:Are there T-cells present and if yes, are they attacking islets?	

Insulin Positive Islet with Insulitis - Case 6198 - TID 3 year duration

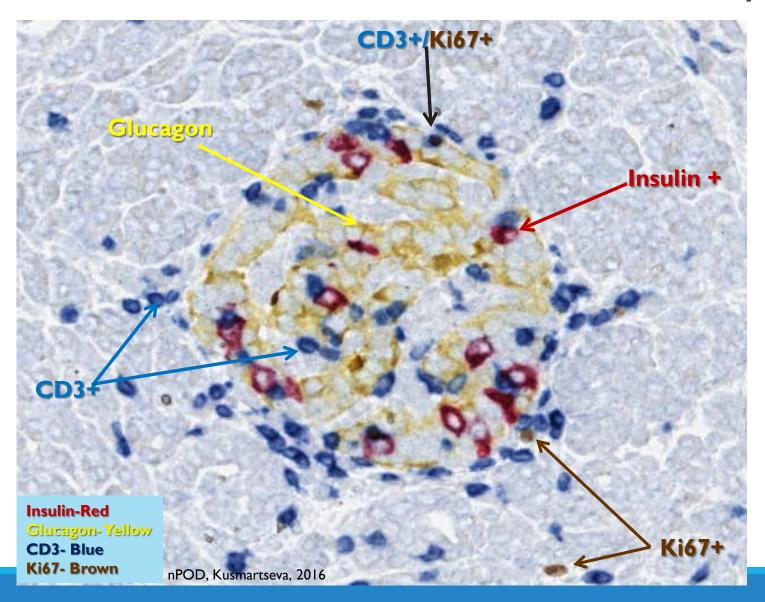

Insulin Negative Islet with Isletitis

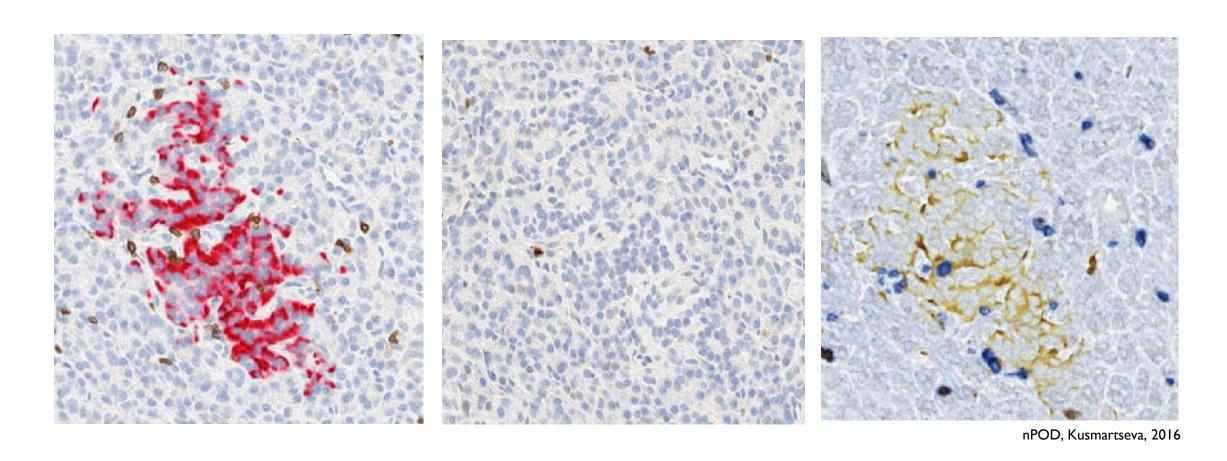

Special Requests

- Screen new blocks or blocks that have not been cut yet
 - Contact us prior to ordering
- Special stains
 - Congo red amyloid
 - Carbol Chromotrope eosinophils
 - CD markers
 - Cytokeratin

Online Pathology

- View slides from browser using Webscope or free ImageScope software
 - Internet Explorer recommended
 - ImageScope free download: http://www.leicabiosystems.com/digital-pathology/digital-pathology-management/imagescope/
 - Only Webscope will work on Mac
- Annotate images and take snapshots
- View clinical history and pancreas histology concurrently
- Advanced search function

Sample Ordering via DataShare

- View detailed clinical histories
- View active projects for each case
- Search for available samples
- Use shopping cart and monitor request status

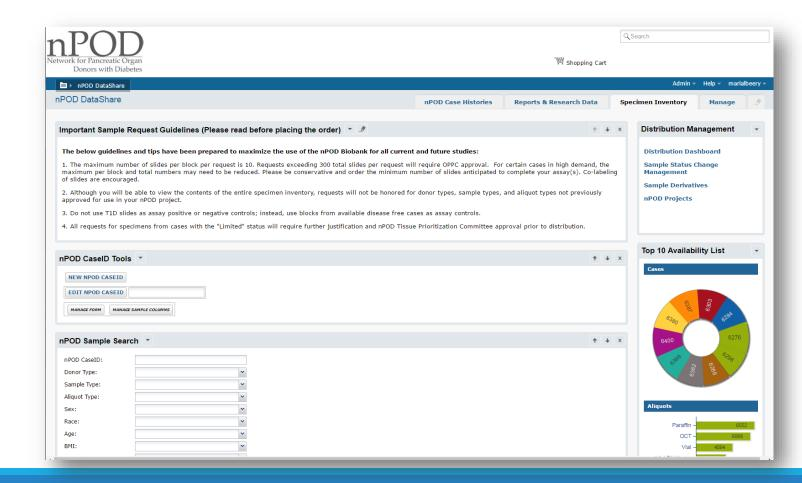

Live Demo

- <u>http://www.jdrfnpod.org/for-investigators/</u>
- http://ahc-path-apr01.ahc.ufl.edu/Login.php
- <u>https://npoddatashare.coh.org/labkey/login/home/login.view</u>